



Carotid Duplex Report

Patient Name: SAMPLE PATIENT
DOB: 29-Sep-49

Physician: DR. SAMPLE
Exam Date: 3-Oct-19

Right	ICA	CCA
*PSV:	68	53
*EDV:	27	14
RICA STENOSIS:	50 - 60%	

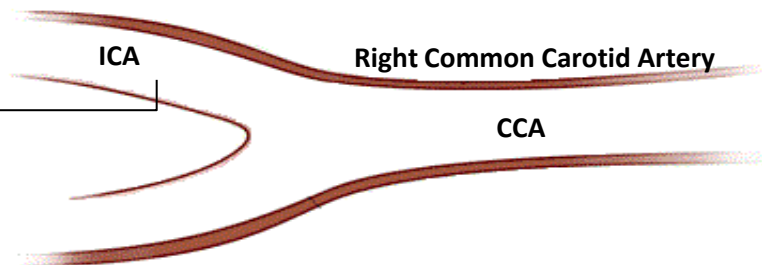

Left	ICA	CCA
*PSV:	53	56
*EDV:	47	19
LICA STENOSIS:	20 - 49%	

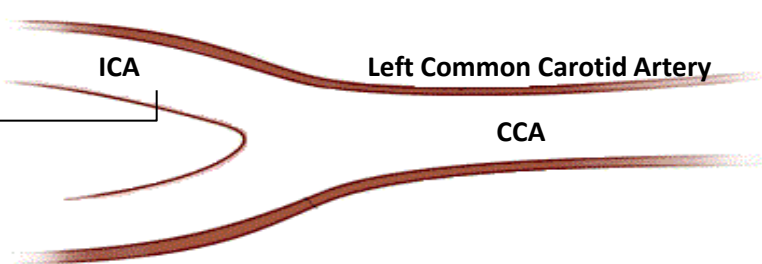

Left Vertebral Artery
Velocity: 45
Direction: Antegrade

Right Vertebral Artery
Velocity: 38
Direction: Antegrade

Vertebral Artery



COMMENT: Dynamic ultrasound scanning of the neck was performed with carotid duplex (Doppler & B-Mode ultrasound) arterial analysis including color flow and spectral analysis; Abnormal bilateral carotid duplex ultrasound exam. Significant plaque found in Right and Left Carotid Artery.

Physicians Signature: _____



